

REPORT- 1

NITISH

किडनी स्टोन PATIENT FEEDBACK

"मेरी दोनों किडनियों में लगभग 620 mm पथरी थी। मैंने करण सिंह जी की आयुर्वेदिक दवा का कोर्स शुरू किया और पहले ही कोर्स में लगभग 568.5 mm (92%) पथरी निकल गई। अब केवल कुछ छोटी पथरियां बाकी हैं और मेरा उपचार जारी है। मैं मिले परिणामों से काफी संतुष्ट हूं।"



Nitish

Age: 34 Diseases: Kidney Stone
Address: Village Jacha P.O. Bassa
Tehsil: Nurpur District: Kangra

BEFORE / AFTER पूरी रिपोर्ट पढ़ें >>>



Kidney Stone Before Medicine



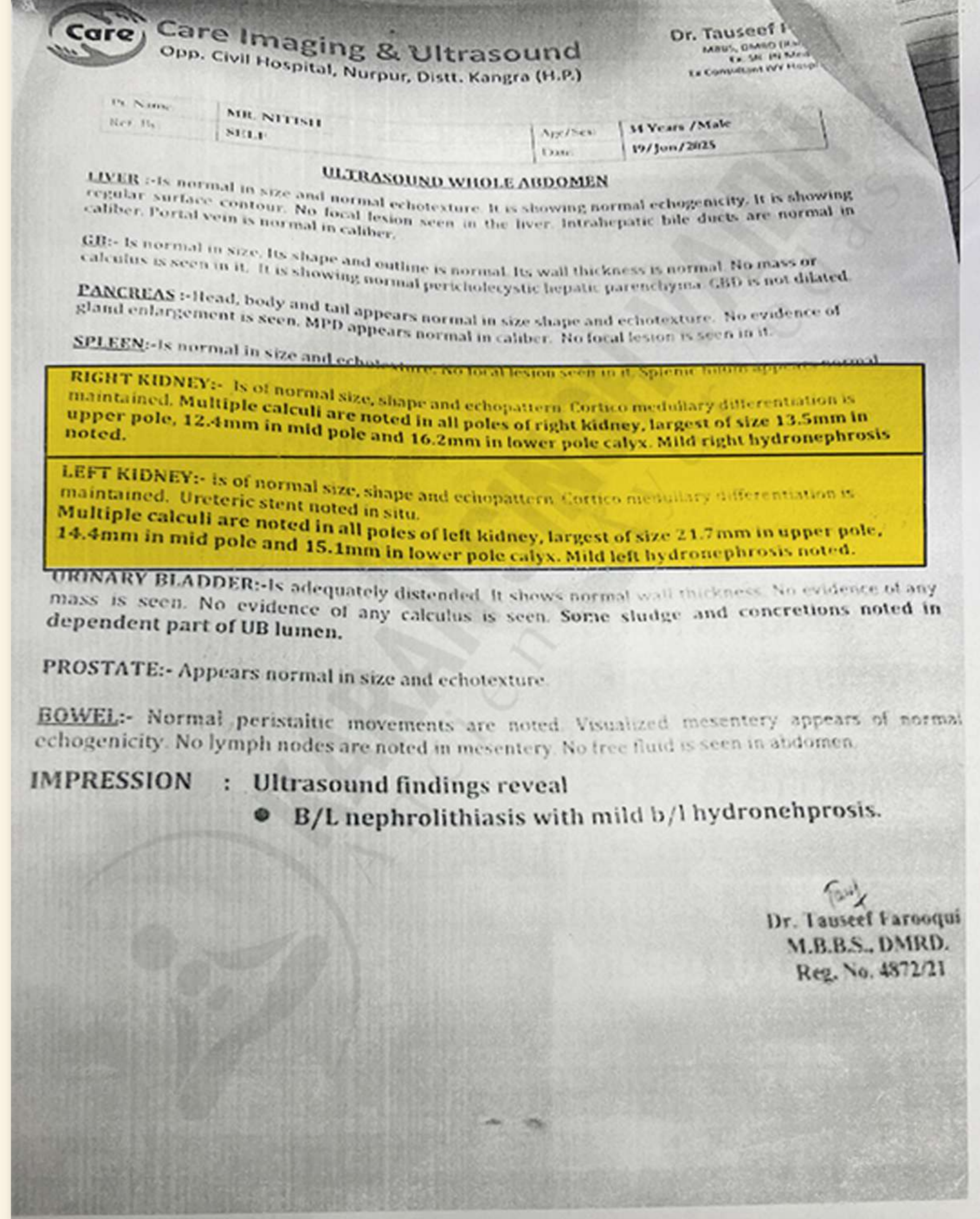

Before Medicine

Right Kidney: Shows a Multiple calculi are noted in all poles of right kidney largest of Size 13.2mm in mid pole & 16.2 in Lower pole calyx (Multiple calculi Approx. 170mm) is noted as per ultrasound reports & images. Mild Hydronephrosis is also noted in Right Kidney.

Left Kidney: Shows a Multiple calculi are noted in all poles of left kidney largest of Size 21.7mm in upper pole, 14.4mm in mid pole & 15.1mm in Lower pole calyx (Multiple calculi Approx. 450mm) is noted as per ultrasound reports & images Mild Hydronephrosis is also noted in left Kidney.

Total : Approx. 620MM Stone in both kidneys.

Kidney Stone After Medicine



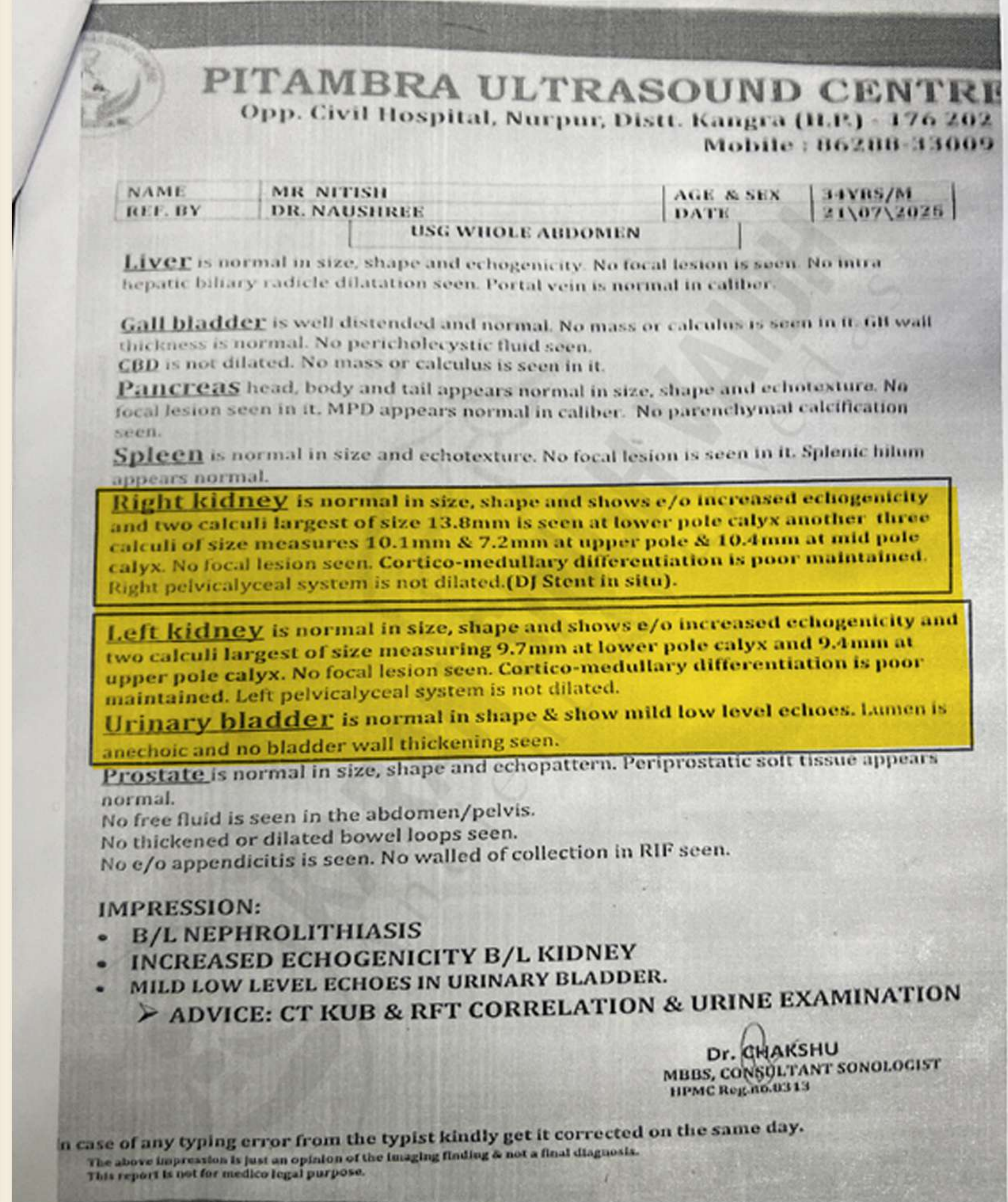

After Medicine

**568.5MM
Removed**

**TOTAL: ONLY FEW STONES
LEFT IN BOTH KIDNEYS AND
OTHER MULTIPLE STONES ARE
100% REMOVED.**

92% Stone Removed from 1st Course

3LAKH+
CHRONIC DISEASE PATIENTS
RECOVERD WITH **AYURVEDA**

Karan Singh Vaidh

आयुर्वेदिक विशेषज्ञ

**BOOK YOUR
CONSULTATION**

82196-58454
88947-72187
80911-34027



Karan Singh Vaidh
Ayurvedic Hospital,
Radhasoami Satsang
GharRoad, Rebaun,
Deoghat, Anji, Solan,
Himachal Pradesh 1732111

Visit Us-

thekaransinghvaidh.com

गॉलब्लैडर स्टोन

PATIENT FEEDBACK

मेरा नाम जसविंदर सिंह है, मेरी उम्र 37 वर्ष है और मैं सेक्टर-4, कुरुक्षेत्र (हरियाणा) का निवासी हूँ। मुझे गॉलब्लैडर में कई पथरियों की समस्या थी। इसके लिए मैंने वैद्य करन सिंह जी से संपर्क किया और उनकी सलाह अनुसार 40 दिन का आयुर्वेदिक कोर्स लिया। कोर्स पूरा होने के बाद करवाई गई अल्ट्रासाउंड रिपोर्ट में पता चला कि मेरी लगभग 85% पथरियां निकल चुकी हैं। पहले जहां कई पथरियां थीं, अब केवल 2-3 MM की 4 छोटी पथरियां शेष हैं। उपचार से मुझे अच्छा लाभ मिला है और मेरा आयुर्वेदिक इलाज अभी भी जारी है। मुझे उम्मीद है कि बची हुई पथरियां भी जल्द समाप्त हो जाएंगी। मैं करण सिंह वैद्य जी का धन्यवाद करता हूँ और उनके उपचार से संतुष्ट हूँ।



Jaswinder Singh

Age: 37 Diseases: Gallbladder Stone

Address: House No. 1992, Sector

District: Kurukshetra State: Haryana



BEFORE / AFTER पूरी रिपोर्ट पढ़ें >>>

Before Medicine

Gall Bladder: is distended ("पित्ताशय/पित्त की थैली का सूजा हुआ होना या फूल जाना") & Shows a multiple calculi within the lumen with posterior acoustic shadowing (Multiple Calculi approx. 80mm) is noted as per ultrasound reports/images.

Total : Approx. 80MM Stone in Gall Bladder.

Gall Bladder Stone Before Medicine



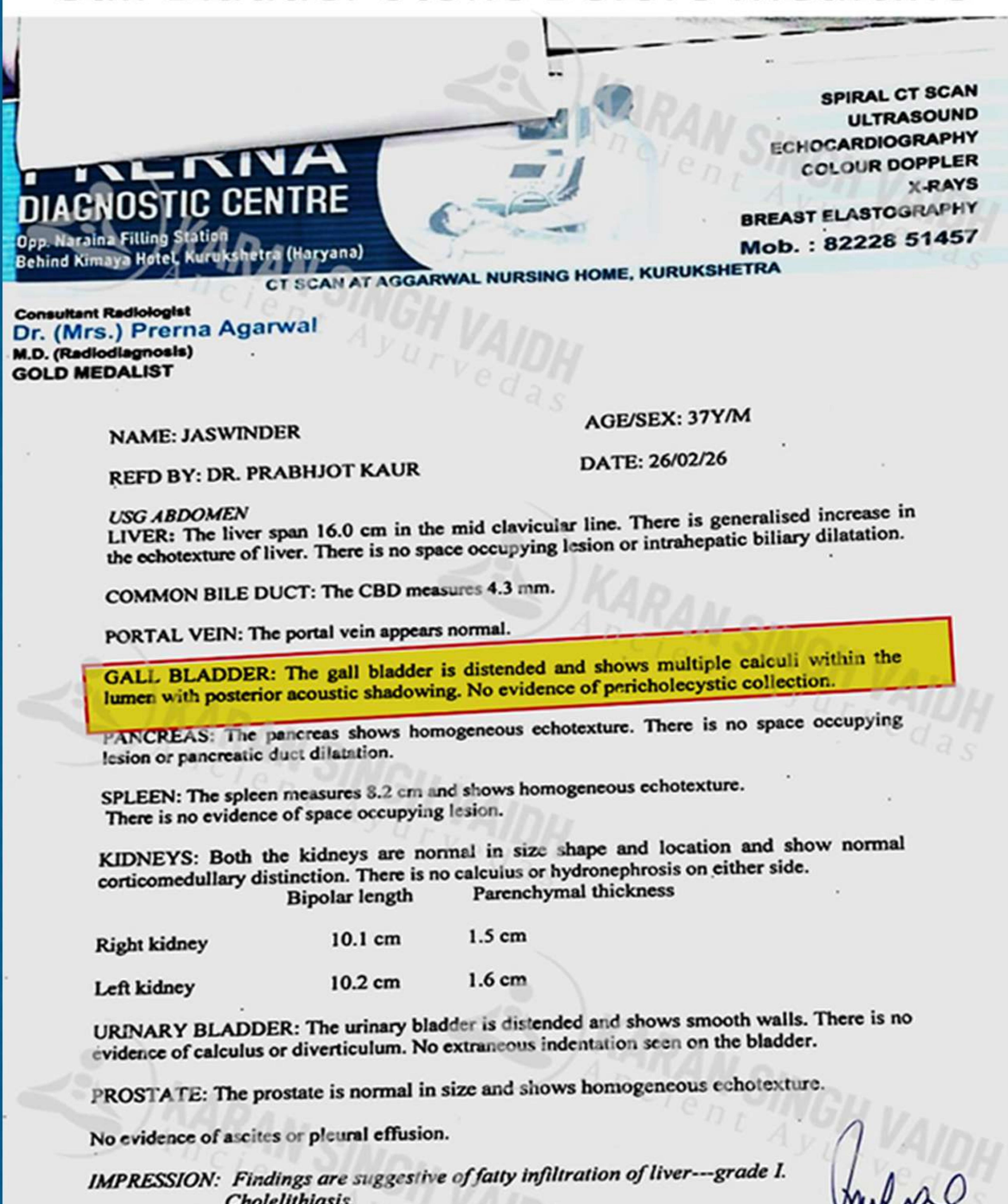

Gall Bladder Stone After Medicine



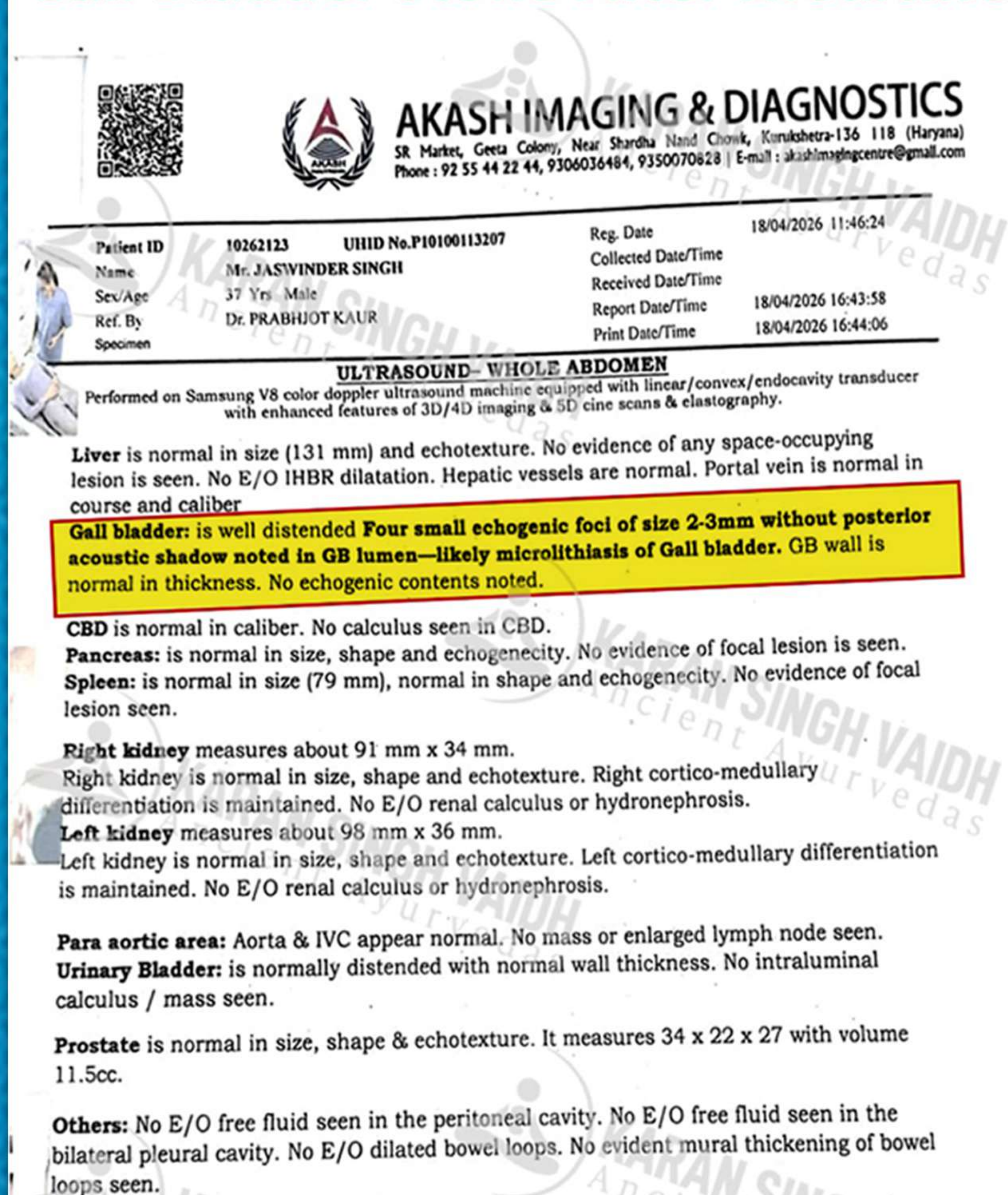

After Medicine

**85%
Removed**

Total : Only four small stones (2-3mm) are left other multiples stones are 100% removed from Gall Bladder after 40 Days of Course

68mm Stone Removed after 40 Days of Course

3LAKH+
 CHRONIC DISEASE PATIENTS
 RECOVERED WITH **AYURVEDA**

Karan Singh Vaidh

आयुर्वेदिक विशेषज्ञ

**BOOK YOUR
CONSULTATION**

82196-58454
 88947-72187
 80911-34027

Karan Singh Vaidh
 Ayurvedic Hospital,
 Radhasoami Satsang
 Ghar Road, Rebaun,
 Deoghat, Anji, Solan,
 Himachal Pradesh 1732111

Visit Us-

thekaransinghvaidh.com

REPORT- 3

PALLAVI



पल्लवी

आयु: - वर्ष

बीमारियाँ: गॉलब्लैडर स्टोन

Address: Village Gaharat,
Post Office Moglu,
Tehsil Sundernagar

District: Mandi

State: Himachal Pradesh

Pin code: 160101



BEFORE / AFTER पूरी रिपोर्ट पढ़ें >>>>

गॉलब्लैडर STONE PATIENT REPORT

मेरा नाम पल्लवी चौहान है। मेरा पता गांव गाहरत, पोस्ट ऑफिस मोगालू, तहसील सुंदरनगर, जिला मंडी, हिमाचल प्रदेश है। मुझे गॉल ब्लैडर में लगभग 10.2 मिमी की पथरी की समस्या थी।

मैंने करण सिंह वैद्य जी का आयुर्वेदिक कोर्स किया। लगभग 40 दिनों के कोर्स के बाद मेरी पथरी पूरी तरह से खत्म हो गई और अब रिपोर्ट में कोई भी स्टोन नहीं पाया गया, मेरे गॉलब्लैडर में अब कोई पथरी नहीं है, और 100% स्टोन रिमूव हो चुका है।

मैं आयुर्वेद और करण सिंह वैद्य जी की बहुत आभारी हूँ, जिन्होंने बिना ऑपरेशन के मेरी समस्या को ठीक किया।

Gall Bladder Stone Before Medicine



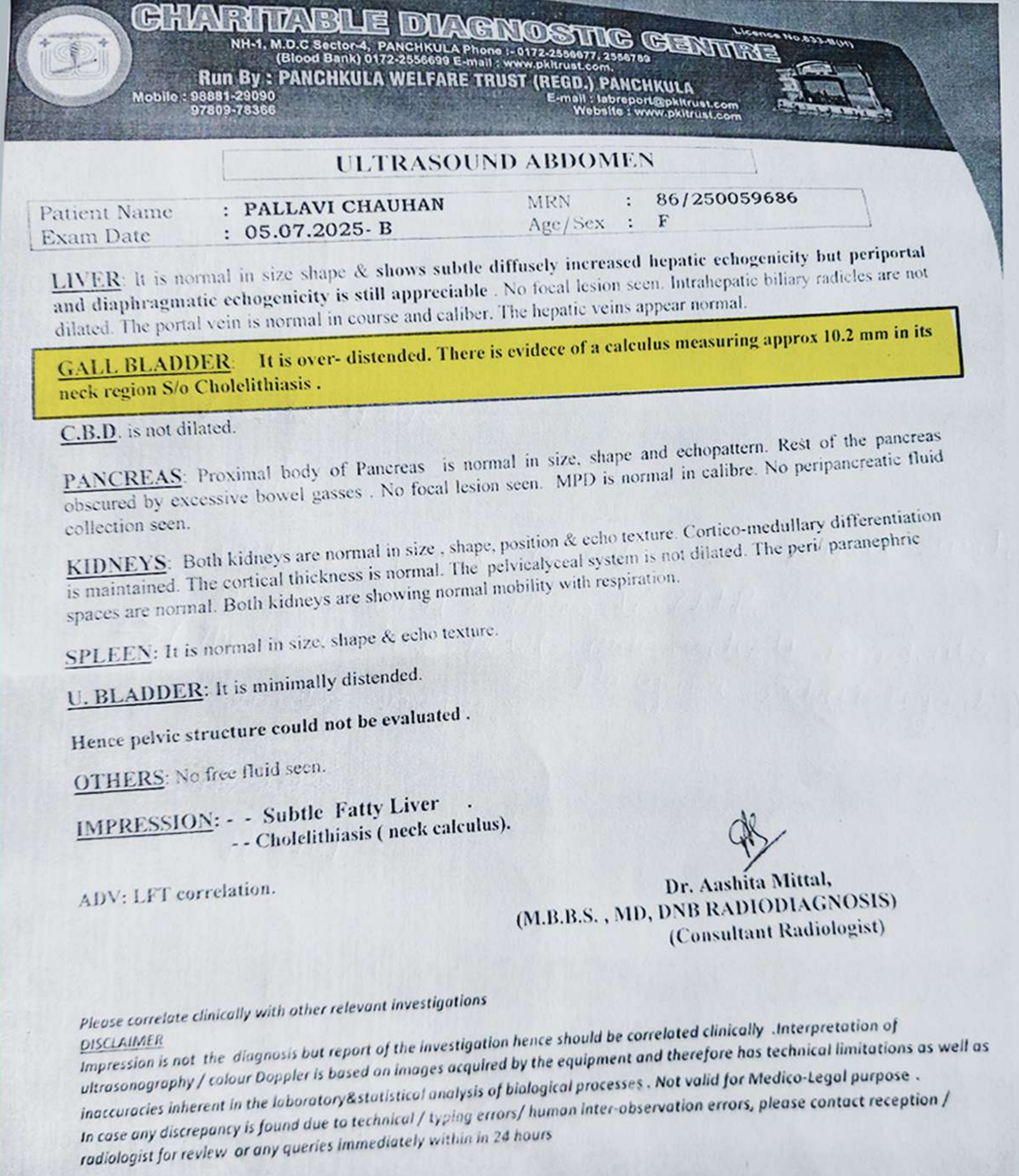

Before Medicine

Gall Bladder: is over-distended (पित्ताशय अधिक फैल गया है) and There is evidence of calculus measuring approx. 10.2mm in its neck region. Calculus is noted as per ultrasound reports & images.

Total : Approx. 10.2MM Stone in Gall Bladder.

After Medicine

**100%
Removed**

**Total : No Stone Found.
100% stone removed from
Gall Bladder after 40 Days of
Course.**

**10.2mm Stone Removed from 1st
Course**

Gall Bladder Stone After Medicine



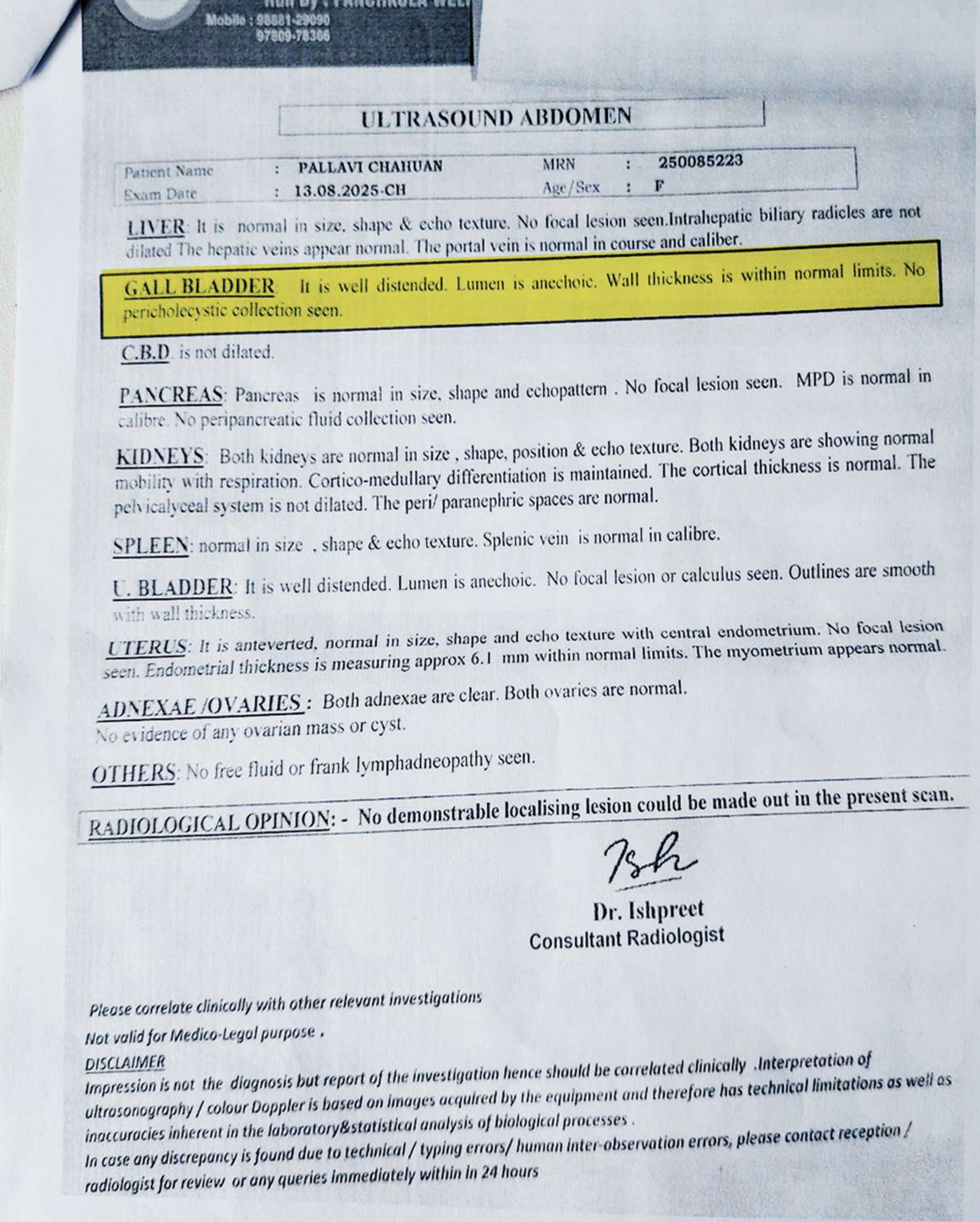

**2 लाख+लोग आजमा चुके हैं, आप भी आजमाएँ
हर प्रकार की पथरी से मुक्ति पायें।**

करण सिंह वैद्य
आयुर्वेदिक विशेषज्ञ

**BOOK YOUR
CONSULTATION**

82196-58454
88947-72187
80911-34027



**Karan Singh Vaidh
Ayurvedic Hospital,**
Radhasoami Satsang Ghar
Road, Rebaun, Deoghat,
Anji, Solan,
Himachal Pradesh 1732111



Visit Us-

thekaransinghvaidh.com

REPORT- 4

BALLU RAM



KARAN SINGH VAIDH
Ancient Ayurvedas



गॉलब्लैडर स्टोन

PATIENT FEEDBACK

मेरा नाम बालू राम है। मेरी उम्र 88 वर्ष है। मैं V.P.O. मुस्तफाबाद, जिला यमुनानगर, हरियाणा का रहने वाला हूँ। मुझे गॉलब्लैडर में कई पथरियाँ थीं। अल्ट्रासाउंड रिपोर्ट के अनुसार पहले 6-10 mm की कई पथरियाँ दिखाई दे रही थीं। मैं ऑपरेशन नहीं करवाना चाहता था, इसलिए मैंने करण सिंह वैद्य से 40 दिन का आयुर्वेदिक कोर्स लिया। कोर्स के बाद कराए गए अल्ट्रासाउंड में पहले की तुलना में लगभग 80% पथरी कम दिखाई गई और अब केवल कुछ छोटी पथरियाँ (few small calculi) ही दिखाई दे रही हैं। मेरा उपचार अभी भी जारी है, और मुझे आगे भी अच्छे परिणाम की उम्मीद है। मैं करण सिंह वैद्य का धन्यवाद करता हूँ और उनके मार्गदर्शन में अपना उपचार जारी रखे हुए हूँ।

Balu Ram
Age: 88 **Diseases:** Gallbladder Stone
Address: V.P.O. Mustafabad
District: Yamunanagar **State:** Haryana

BEFORE / AFTER पूरी रिपोर्ट पढ़ें >



Gall Bladder Stone Before Medicine



DR. KAUSHIK'S ADVANCED DIAGNOSTIC CENTRE
Plot No.-1, Malviya Nagar, Near Mission Hospital, Ambala Road,
JAGADHRI - 135003, Distt. YAMUNA NAGAR - (HAR.) ☎ 01732-244132, 01732-298175
UHD:- 7837024773
Date:-5 February 2026
AGE:-85Y/M.

NAME:- MR. BALU RAM
REFD. BY:- DR.
INVESTIGATION:- U.S.G. WHOLE ABDOMEN
REPORT
Liver is normal in size, outline and echotexture. Hepatic veins and portal vein are normal. No intra hepatic biliary dilatation is seen. No focal lesion is seen.
Gall bladder is contracted and few calculi ~6-10mm are seen in it.
CBD is normal in caliber (~6mm) and outline. No obstructive lesion seen.
Pancreas is normal in outline and echotexture. Main pancreatic duct is not dilated.
Right kidney is normal in size, outline, position and shows normal cortical echogenicity. CMD is maintained. No hydronephrosis/ureteric dilatation is seen.
Left kidney is normal in size, outline, position and shows normal cortical echogenicity. CMD is maintained. No hydronephrosis/ureteric dilatation is seen.
Spleen is normal in size, outline and echotexture. No focal lesion is seen.
No significant mesenteric or retroperitoneal lymphadenopathy is seen.
Urinary bladder is well distended and normal. Postvoid residual urine is ~70ml.
Prostate is enlarged in size (Volume ~28.1cc). It is normal in outline and echotexture. No focal lesion is seen.
No evidence of free fluid is seen in pelvis.
IMPRESSION:- 1. Cholelithiasis with chronic cholecystitis.
2. Grade I prostatomegaly with significant postvoid residual urine.

Dr. Vikas Kaushik
M.D. Radiodiagnosis & Imaging
PGIMER, CHANDIGARH

डॉ. काशिक एडवांस्ड डायग्नोस्टिक सेंटर
This is only a professional opinion & not the diagnosis. Findings should be co-related clinically. Not for Medico Legal Purposes.
गर्भव्य कन्या भ्रूण की जाँच एवं हत्या दण्डनीय अपराध है।

Before Medicine

Gall Bladder: is contracted ("सिकुड़ा हुआ पित्ताशय") & shows a few (कुछ) calculi 6-10mm are seen in it. (Few calculi approx.88mm) is noted as per ultrasound reports/images.

Total : Approx. 88MM Stone in Gall Bladder.

Gall Bladder Stone After Medicine



DR. KAUSHIK'S ADVANCED DIAGNOSTIC CENTRE
Plot No.-1, Malviya Nagar, Near Mission Hospital, Ambala Road,
JAGADHRI - 135003, Distt. YAMUNA NAGAR - (HAR.) ☎ 01732-244132, 01732-298175
UHD:- 7837024773
Date:-3 April 2026
AGE:-88Y/M.

NAME:- MR. BALLU RAM
REFD. BY:- DR.
INVESTIGATION:- U.S.G. WHOLE ABDOMEN
REPORT
Liver is normal in size, outline and echotexture. Hepatic veins and portal vein are normal. No intra hepatic biliary dilatation is seen. No focal lesion is seen.
Gall bladder is partially distended and few small calculi are seen in it.
CBD is normal in caliber (~6mm) and outline. No obstructive lesion seen.
Pancreas is normal in outline and echotexture. Main pancreatic duct is not dilated.
Right kidney is normal in size, outline, position and shows normal cortical echogenicity. CMD is maintained. No hydronephrosis/ureteric dilatation is seen.
Left kidney is normal in size, outline, position and shows normal cortical echogenicity. CMD is maintained. There is ~4.5mm calculus seen in lower calyx. No hydronephrosis/ureteric dilatation is seen.
Spleen is normal in size, outline and echotexture. No focal lesion is seen.
No significant mesenteric or retroperitoneal lymphadenopathy is seen.
Urinary bladder is well distended and normal. Postvoid residual urine is ~70ml.
Prostate enlarged in size ~43x42x34mm. Volume ~32.4cc. It is normal in outline and echotexture. No focal lesion is seen.
No evidence of free fluid is seen in pelvis.
IMPRESSION:- 1. Grade II prostatomegaly with significant postvoid residual urine.
2. Cholelithiasis.
3. Left renal calculus.

Dr. Vikas Kaushik
M.D. Radiodiagnosis & Imaging
PGIMER, CHANDIGARH

डॉ. काशिक एडवांस्ड डायग्नोस्टिक सेंटर
This is only a professional opinion & not the diagnosis. Findings should be co-related clinically. Not for Medico Legal Purposes.
गर्भव्य कन्या भ्रूण की जाँच एवं हत्या दण्डनीय अपराध है।

After Medicine

80% Removed

Total : Gall Bladder Only Shows a few small calculi ("छोटी पथरी") are seen in it. After 40 Days of course other stones are 100% removed.

Approx. 70mm Stone Removed after 40 Days of Course



KARAN SINGH VAIDH
Ancient Ayurvedas



3LAKH+

CHRONIC DISEASE PATIENTS
RECOVERED WITH **AYURVEDA**

Karan Singh Vaidh

आयुर्वेदिक विशेषज्ञ

BOOK YOUR
CONSULTATION

82196-58454
88947-72187
80911-34027



Karan Singh Vaidh
Ayurvedic Hospital,
Radhasoami Satsang
GharRoad, Rebaun,
Deoghat,Anji, Solan,
Himachal Pradesh 1732111



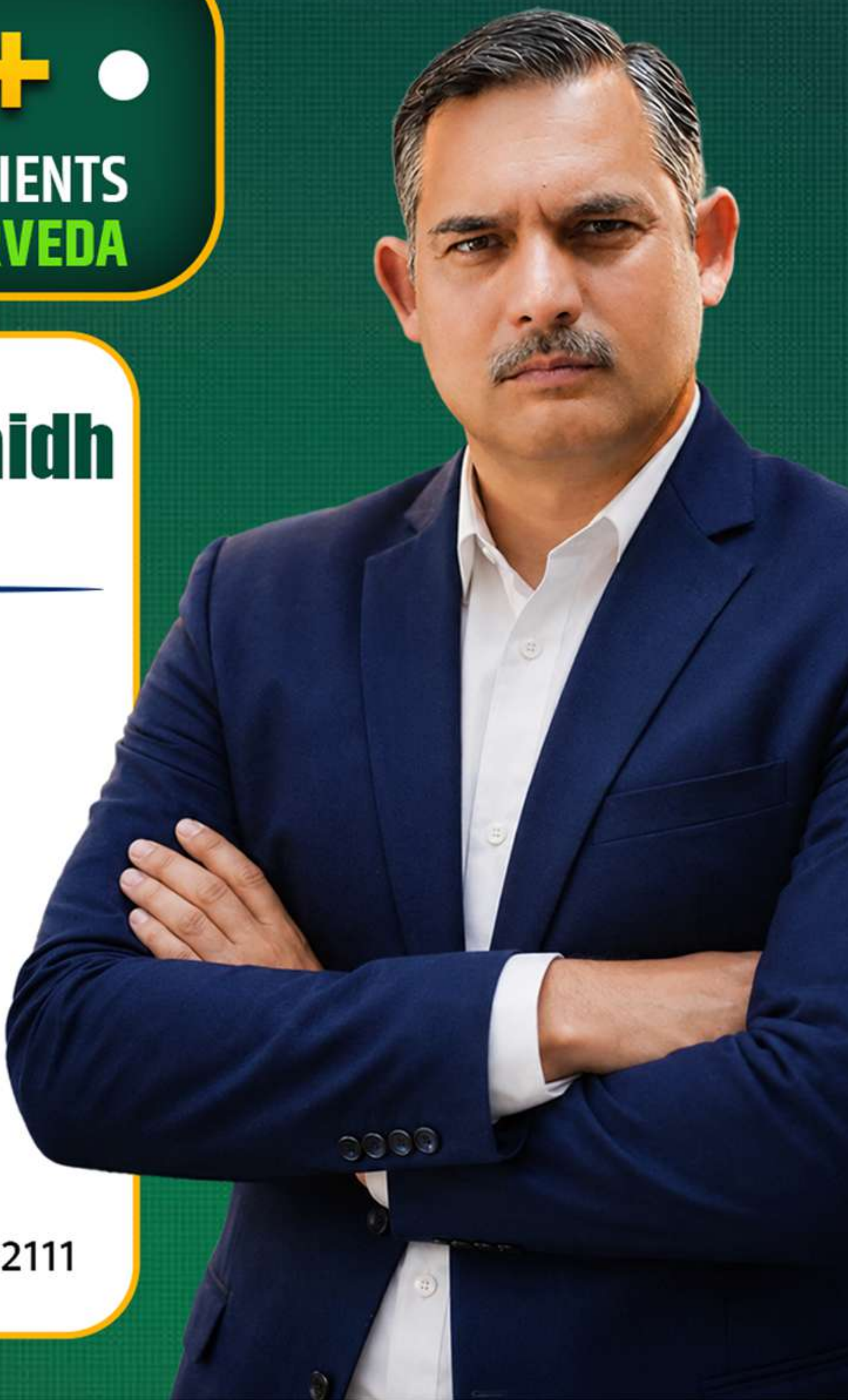

Visit Us-

thekaransinghvaidh.com

REPORT- 5

ANJALI



गॉलब्लैडर स्टोन PATIENT FEEDBACK

मेरा नाम अंजलि है। मुझे पित्ताशय (Gall Bladder) में 22 mm की पथरी थी, जिसकी वजह से काफी परेशानी हो रही थी। फिर मुझे करण सिंह वैद्य जी के बारे में पता चला और मैंने उनका 40 दिनों का GBS Course किया। कोर्स पूरा होने के बाद दोबारा अल्ट्रासाउंड करवाया, जिसमें पथरी और इन्फेक्शन दोनों पूरी तरह खत्म पाए गए। अब मैं बिल्कुल स्वस्थ महसूस कर रही हूँ।



Anjali

Age: 24

Address: Jalandhar, Punjab

Diseases: Gallbladder Stone



BEFORE / AFTER पूरी रिपोर्ट पढ़ें >>>

Gall Bladder Stone Before Medicine

SUPER SCANNING & DIAGNOSTICS (P) LTD A whole new dimension of Diagnostic Intelligence.

NAME: ANJALI
USG: ABDOMEN
AGE/SEX: 24Y/F
REFD. BY: DR. PIYUSH KALLA
DATED: 18-Sep-25

USG ABDOMEN

LIVER:
Liver is normal in size and echopattern. No focal lesion seen.
Porta hepatis is normal.
IHBRs are not dilated.

G.B.:
Normally distended. A echogenic focus with DAS s/o calculus are seen in G.B lumen, measuring approx. 22mm. Pericholecystic edema seen.
CBD is normal in caliber.

PANCREAS:
Head and body are normal in size and echopattern. Tail is obscured by bowel gas.

SPLEEN:
Normal in size and echopattern.

KIDNEYS:
Both kidneys are normal in size and echotexture.
Cortico-medullary differentiation is well made out.
There is no evidence of hydronephrosis or calculus.

U.BLADDER:
Partially distended and grossly normal.

PELVIS:
Suboptimally visualized and grossly normal.

No free fluid seen in abdomen.

RADIOLOGICAL OPINION: Findings reveal
• Cholelithiasis with acute cholecystitis.
To correlate clinically and with lab investigations.

Dr. Mantej Singh Sooch
MD Radiodiagnosis
Formerly at SMS Medical College, Jaipur

Before Medicine

Gall Bladder:

Shows an echogenic focus with DAS calculus are seen in G.B lumen, measuring approx. 22mm. Pericholecystic edema (पित्ताशय की सूजन या संक्रमण) seen noted as per ultrasound reports/images.

Total : Approx. 22MM Stone in Gall Bladder.

Gall Bladder Stone After Medicine

SONDHI HOSPITAL & SCANNING CENTRE
a Peer Road, Jalandhar City | Phone: 98881-39899 | email: sondhi2000@gmail.com

PATIENT NAME:- ANJALI 24/F
REF BY DR BALBIR SINGH
DATE 19/04/2026

ON REAL TIME B MODE SONOGRAPHY

LIVER:-
Liver is normal in size and shape echopattern is homogenous IHBRs are normal.
No SOL is seen. CBD is normal in caliber, no calculus is seen in it. its measurin 13.5cm

GALL BLADDER:-
GB is normal in size and shape with no sol

PANCREAS:-
Pancreas is normal in size, shape & echopattern. No SOL is seen.

SPLEEN:-
Spleen is normal in size, shape & echotexture.

RT. KIDNEY:-
Rt. Kidney is normal in size & shape. CM differentiation is well maintained.

LT. KIDNEY:-
Lt. Kidney is normal in size & shape. CM differentiation is well maintained

URINARY BLADDER:-
UB is normal in size and shape with no sol
uterus is normal in size and shape with no sol

IMPRESSION NORMAL STUDY

Further evaluation & clinical correlation is suggested.

DR. HAPPY SONDHI
(SONOLOGIST)
PMC Regn. No: 41578
P.G. Diploma in Sonography

Not all anomalies can be detected on Sonography, owing to the technical limitations there may be false interpretations.
This is a professional opinion and not the final diagnosis. All measurements are subjected to statistical variations.
Pre-Natal Sex determination is not done in this Hospital as it is prohibited under Law.

After Medicine

**100%
Removed**

Total : No Stone & Infection found after 40 Days of course. 100% Gall Stone removed.

Approx. 22mm Stone Removed after 40 Days of Course



3LAKH+

CHRONIC DISEASE PATIENTS
RECOVERD WITH AYURVEDA

Karan Singh Vaidh

आयुर्वेदिक विशेषज्ञ

**BOOK YOUR
CONSULTATION**

82196-58454
88947-72187
80911-34027



Karan Singh Vaidh
Ayurvedic Hospital,
Radhasoami Satsang
Ghar Road, Rebaun,
Deoghat, Anji, Solan,
Himachal Pradesh 1732111

Visit Us-

thekaransinghvaidh.com

REPORT- 6



किडनी स्टोन

PATIENT FEEDBACK

मेरा नाम **दलबीर सिंह** है और मैं **पानीपत, हरियाणा** का निवासी हूँ। मुझे दोनों किडनियों में पथरी की समस्या थी। इलाज शुरू करने से पहले मेरी दोनों किडनियों में कुल **18.4 MM** पथरी थी। वैद्य करण सिंह जी का 6 दिन का कोर्स करने के बाद मेरी लगभग **14.4 MM** पथरी निकल गई, जिससे मुझे **78%** लाभ मिला। अब दोनों किडनियों में केवल लगभग 4.0 मिमी के छोटे-छोटे कण ही बचे हैं। मैं इस परिणाम से बहुत खुश हूँ और पथरी की समस्या से राहत दिलाने के लिए **करण सिंह वैद्य जी** का हृदय से धन्यवाद करता हूँ।



Dalbir Singh

Age: 52 Diseases: Kidney Stone

Address: Village Madaluda

State: Haryana



BEFORE / AFTER पूरी रिपोर्ट पढ़ें >>>

DALBIR SINGH

Kidney Stone Before Medicine



Patient Name: Dalbir Singh	Age/Sex: 51 Y / M
UHID: 14350	Date: 26-07-2025

ULTRASOUND WHOLE ABDOMEN

Liver is normal in size with increased echogenicity s/o grade I fatty liver. No focal space occupying lesion is seen within liver parenchyma. Intrahepatic biliary radicles are not dilated. Portal vein is normal in calibre.

Gall bladder is normally distended. Wall is not thickened. No calculus or mass lesion is seen in gall bladder. Common bile duct is not dilated.

Pancreas is of normal in size and contour. Echo-pattern is normal. No focal lesion is seen within pancreas.

Spleen is normal in size. Echotexture is normal. No focal Lesion is seen.

Right kidney is normally sited and is of normal size, shape and echotexture. Cortico medullary echoes are normal. A calculus of size 3.5mm is seen at middle pole. A simple cortical cyst of size 7.0 x 9.0mm is seen at middle pole.

Left kidney is normally sited and is of normal size, shape and echotexture. Cortico medullary echoes are normal. Two calculi of size 10.9 mm & 4.0mm are seen at lower pole.

Urinary bladder is normal in distension and shows normal wall thickness. No calculi or mass lesion is seen.

Prostate: Normal in size and echotexture. No evidence of any focal lesion seen. No evidence of free fluid / retroperitoneal lymphadenopathy seen.

IMPRESSION:

- Grade I fatty liver
- Bilateral renal calculi
- Right renal cortical cyst

Please correlate clinically.

DR. RAJENDRA SINGH PUNIA
DNB - RADIO-DIAGNOSIS
(CONSULTANT)
HN -19123

Before Medicine

Right Kidney: Shows a Calculus of size 3.5mm is seen in mid pole of right kidney. Calculus is noted as per ultrasound reports/images.

Left Kidney: Shows a Two calculi of size 10.9mm & 4.0mm is seen in lower pole of left kidney. Calculus is noted as per ultrasound reports/images.

Total : Approx. 18.4MM Stone in Both Kidneys.

Kidney Stone After Medicine



59-60, Devi Murti Colony
Near Devi Mandir, Panipat (Haryana)
0180-4080101, 8950455445
devimurthihospital@gmail.com
www.devimurthihospital.com

Name :	MR. DALBIR SINGH	Age/Sex:	52 M
Ref By :	SELF	Date:-	21.09.2025

ULTRASOUND WHOLE ABDOMEN

Liver is enlarged in size and measures 17.1 cms and shows increased echotexture suggestive of grade-I fatty liver. No focal space occupying lesion is seen within liver parenchyma. Intrahepatic biliary radicles are not dilated. Portal vein is normal in calibre.

Gall bladder is partially distended. Wall is not thickened. No calculus or mass lesion is seen in gall bladder. Common bile duct is not dilated.

Pancreas is of normal in size and contour. Echo-pattern is normal. No focal lesion is seen within pancreas.

Spleen is normal in size and measures - 9.6 cm. Echotexture is normal. No focal Lesion is seen.

Right kidney is normally sited and is of normal size measures - 10.5x4.3 cm, shape and echotexture. Cortico medullary echoes are normal. No focal mass lesion is seen. Right kidney shows a calculus of size measuring 4.0 mm in middle pole

Left kidney is normally sited and is of normal size measures - 11.6x5.3 cm, shape and echotexture. Cortico medullary echoes are normal. No focal mass lesion is seen. Left kidney shows few concretions at lower pole

Urinary bladder is normal in distension and shows normal wall thickness. No calculi or mass lesion is seen.

Prostate: Enlarged in size and heterogeneous in echotexture. It measures 3.5x4.5x2.5 cm in (Volume- 33 cc) No evidence of any focal lesion.

No evidence of retroperitoneal lymphadenopathy seen

IMPRESSION:

- Hepatomegaly with grade I fatty liver
- Non obstructive bilateral renal calculi
- Grade I prostatomegaly.

Please correlate clinically.

DR. SAHIL GARG
M.D. - RADIO-DIAGNOSIS
(SENIOR CONSULTANT)
HMC 010661

DR. PRATEEK KADYAN
M.D. - RADIO-DIAGNOSIS
(CONSULTANT)
HMC 27284



follow us on @devimurthihospital

NOT FOR MEDICO LEGAL PURPOSE

After Medicine

78%
Removed

TOTAL: ONLY 4.0MM & CONCRETION (रेतीले कण) ARE LEFT IN BOTH KIDNEYS AFTER TAKING 6 DAYS COURSE.

14.4mm Stone Removed from 1st Course



KARAN SINGH VAIDH
Ancient Ayurvedas



• **3LAKH+** •
CHRONIC DISEASE PATIENTS
RECOVER WITH **AYURVEDA**

Karan Singh Vaidh

आयुर्वेदिक विशेषज्ञ

**BOOK YOUR
CONSULTATION**

82196-58454
88947-72187
80911-34027



Karan Singh Vaidh
Ayurvedic Hospital,
Radhasoami Satsang
Ghar Road, Rebaun,
Deoghat, Anji, Solan,
Himachal Pradesh 1732111



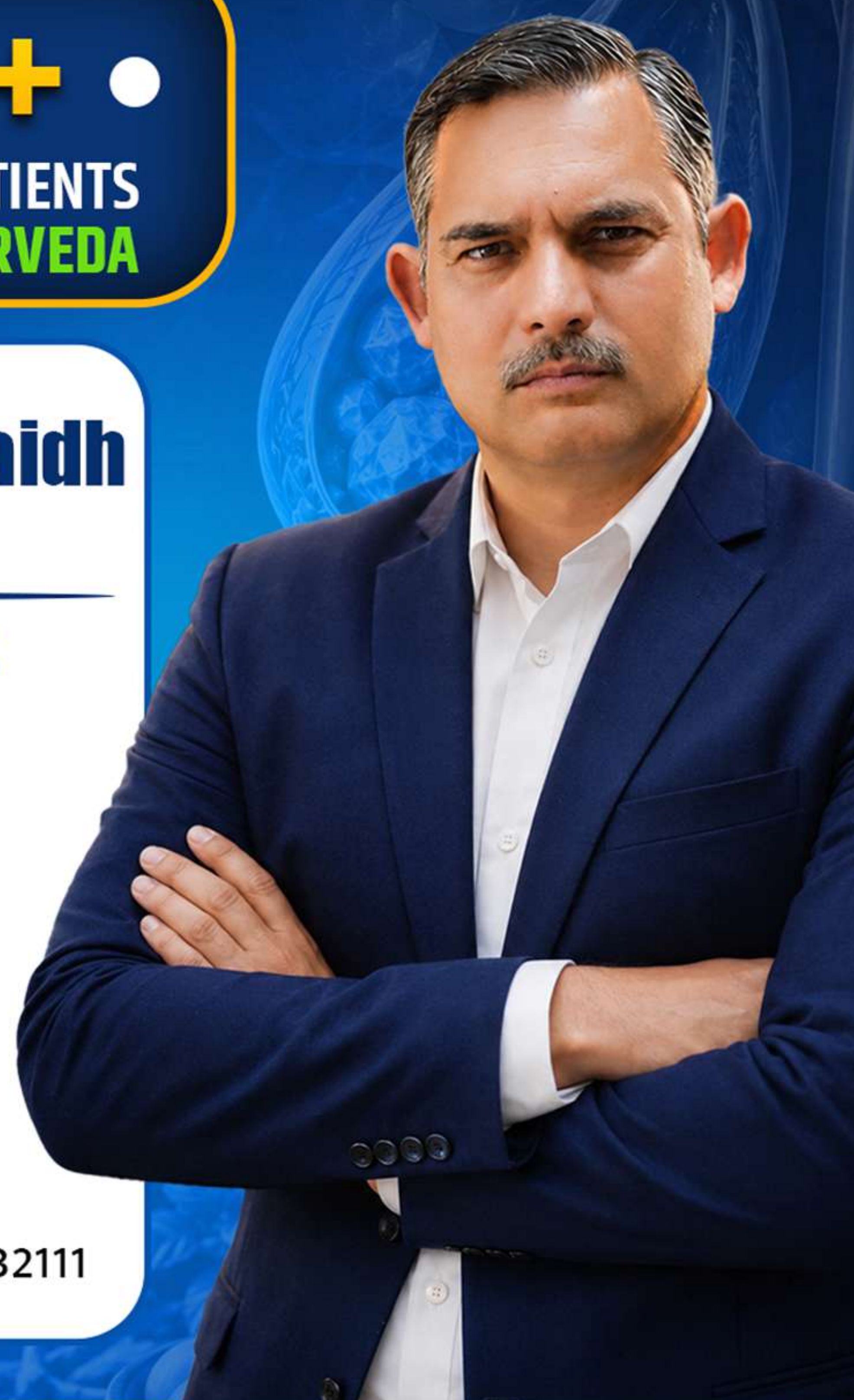

Visit Us-

thekaransinghvaidh.com

REPORT- 8



गॉलब्लैडर स्टोन PATIENT FEEDBACK

“मेरा नाम जगदीश सिंह है और मेरी गॉलब्लैडर में लगभग 114mm तक पथरी थी। ऑपरेशन से डर लग रहा था, तभी मैंने करण सिंह वैद्य जी की आयुर्वेदिक दवा ली। सिर्फ 40 दिनों में मेरी 79% पथरी पूरी तरह खत्म हो गई और अब मैं बिल्कुल ठीक हूँ। मैं दिल से उनका धन्यवाद करता हूँ।”



जगदीश सिंह

Age: 73 **Diseases:** Gallbladder Stone
Address: Village Rajendranagar,
Post office Bhatiyal, Tehsil Baijnath
District: Kangra, **State:** Himachal Pradesh

BEFORE / AFTER पूरी रिपोर्ट पढ़ें >>>



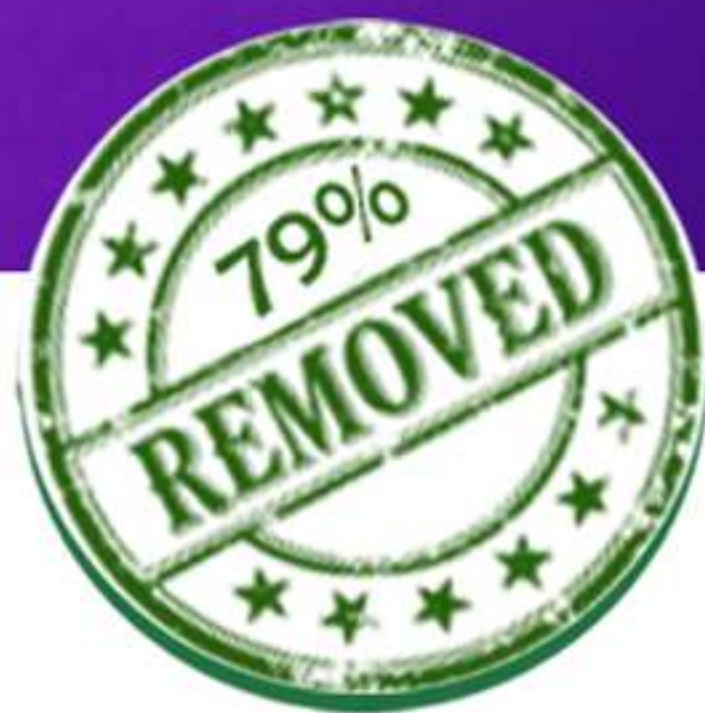

JAGDISH SINGH

Gall Bladder Stone Before Medicine

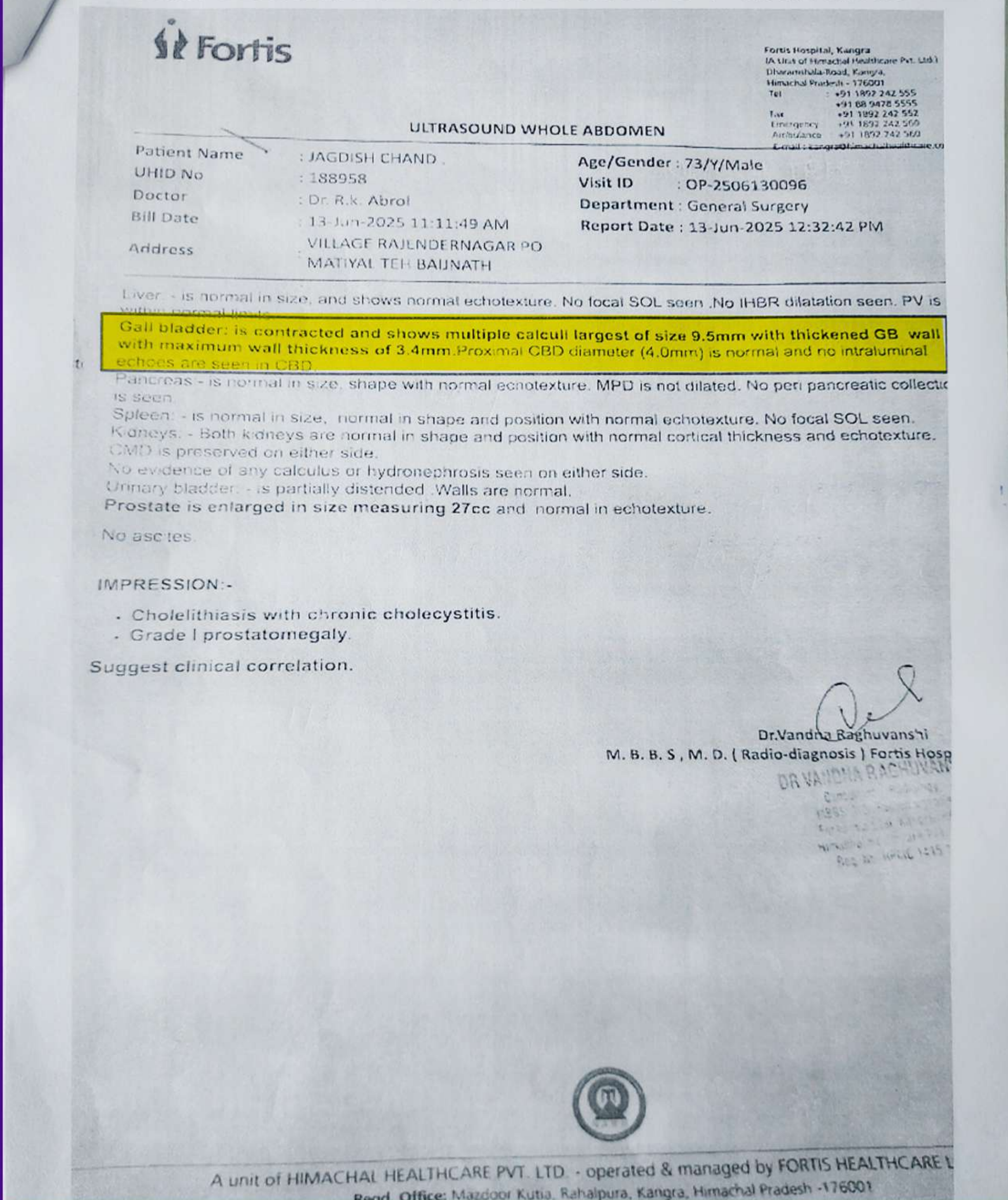

Before Medicine

Gall Bladder: is contracted ("सिकुड़ा हुआ पित्ताशय".इसका मतलब है कि पित्ताशय का आकार सामान्य से छोटा हो गया है) and there is evidence of multiple calculi largest measuring approx. 9.5mm.(Multiple calculi approx.114mm) is noted as per ultrasound reports & images.

Total : Approx.114MM Stone in Gall Bladder.

Gall Bladder Stone After Medicine



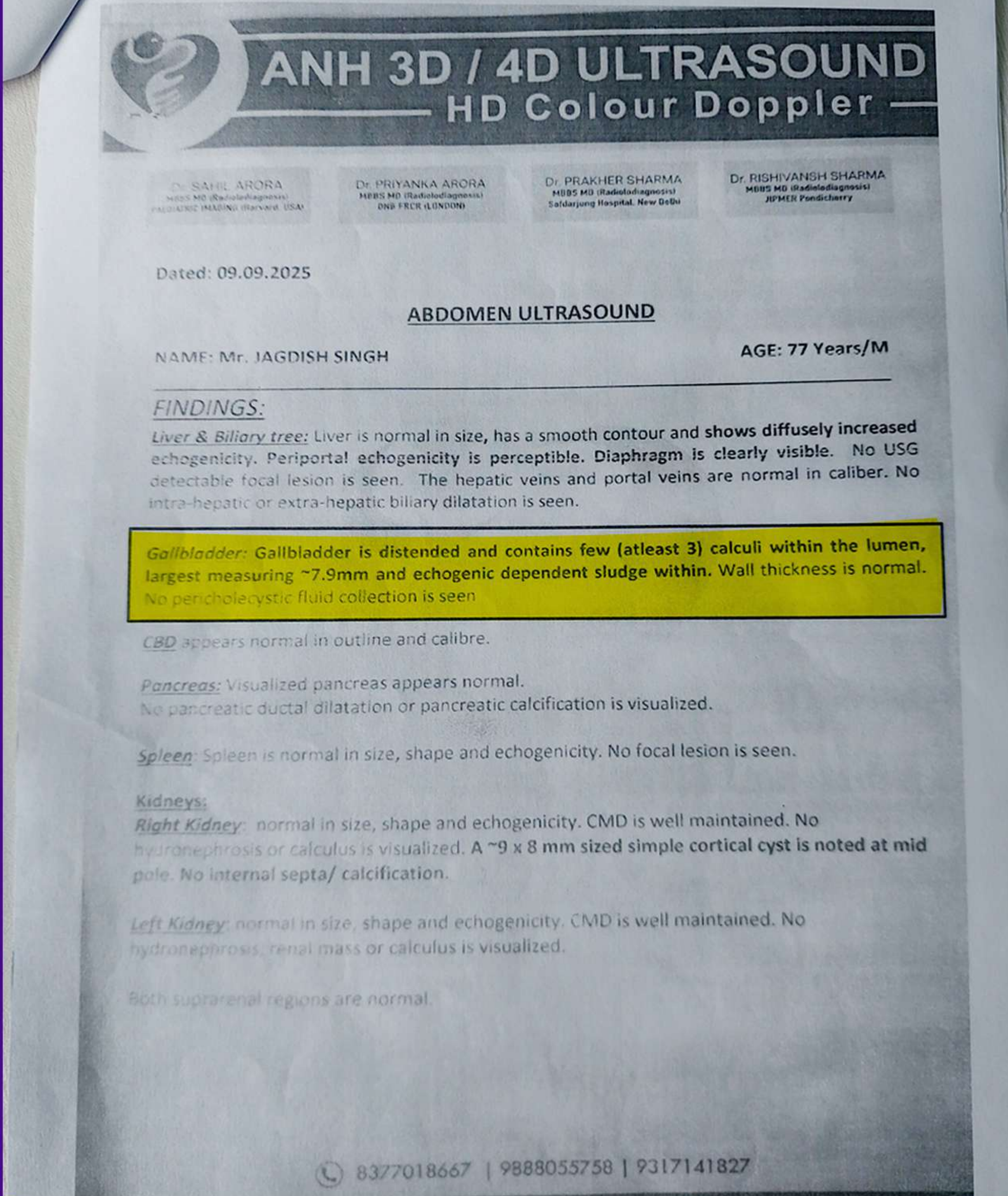

After Medicine

90.3MM Removed

Total : Only three stones are left other multiple stone are 100% removed from Gall Bladder after 40 Days of Course.

79% Stone Removed from 1st Course



किडनी व
गॉलब्लैडर स्टोन का
आयुर्वेदिक समाधान
करण सिंह वैद्य के साथ

**BOOK YOUR
CONSULTATION**
82196-58454
88947-72187
80911-34027



**Karan Singh Vaidh
Ayurvedic Hospital,**
Radhasoami Satsang Ghar
Road, Rebaun, Deoghat,
Anji, Solan,
Himachal Pradesh 173212





रीता

आयु: 48 वर्ष

बीमारियाँ: गॉलब्लैडर स्टोन

पता: D/O: भाग सिंह,
गाँव देहरा, करियाना
(6591), कांगड़ा

जिला: कांगड़ा

राज्य: हिमाचल प्रदेश (H.P.)

पिन कोड: 177117

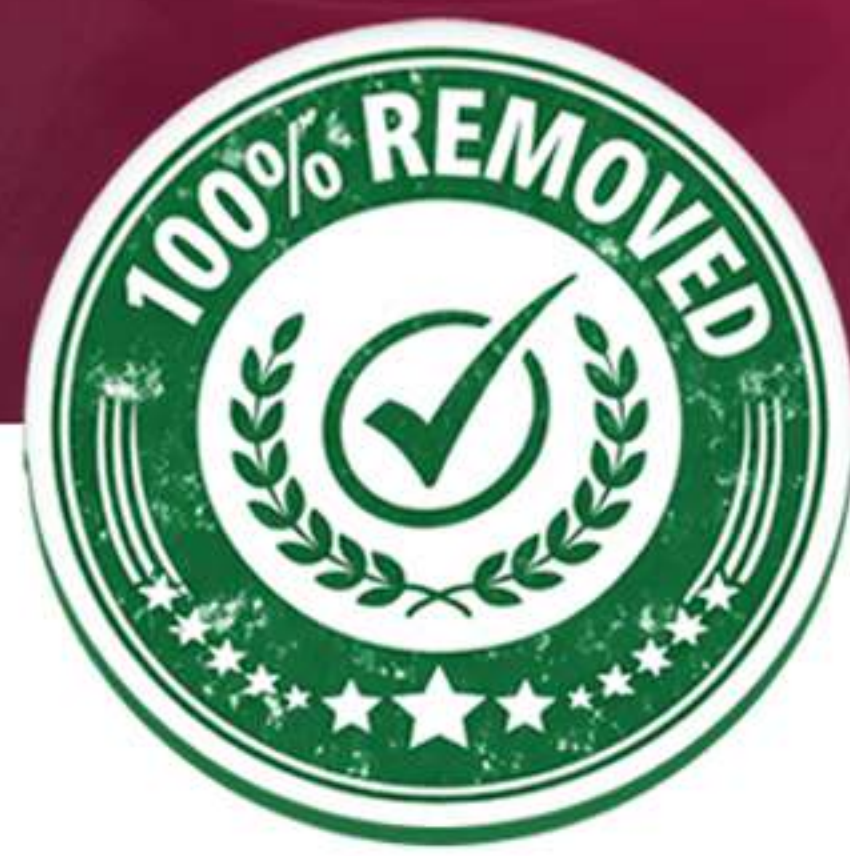

गॉलब्लैडर
STONE
PATIENT FEEDBACK

मैं रीता (उम्र 48 वर्ष), जिला कांगड़ा, हिमाचल प्रदेश से हूँ। मुझे गॉलब्लैडर में पथरी की समस्या थी। अल्ट्रासाउंड रिपोर्ट के अनुसार मेरे गॉलब्लैडर में कई पथरियां थीं, जिनका कुल साइज लगभग 88.5 mm था, साथ ही biliary sludge भी मौजूद था।

इसके बाद मैंने करण सिंह वैद्य जी से आयुर्वेदिक इलाज शुरू किया और उनका पूरा 120 दिनों का कोर्स लिया। इलाज के दौरान मुझे काफी आराम मिला और धीरे-धीरे मेरी समस्या खत्म हो गई।

कोर्स पूरा होने के बाद करवाई गई रिपोर्ट में यह पाया गया कि मेरे गॉलब्लैडर में अब कोई पथरी नहीं है, और 100% स्टोन रिमूव हो चुका है।

आज मैं पूरी तरह से स्वस्थ हूँ और बिना ऑपरेशन के आयुर्वेदिक उपचारसे ठीक होने पर बहुत संतुष्ट हूँ।

पूरी रिपोर्ट पढ़ें >>>>>>

Gall Bladder Stone Before Medicine



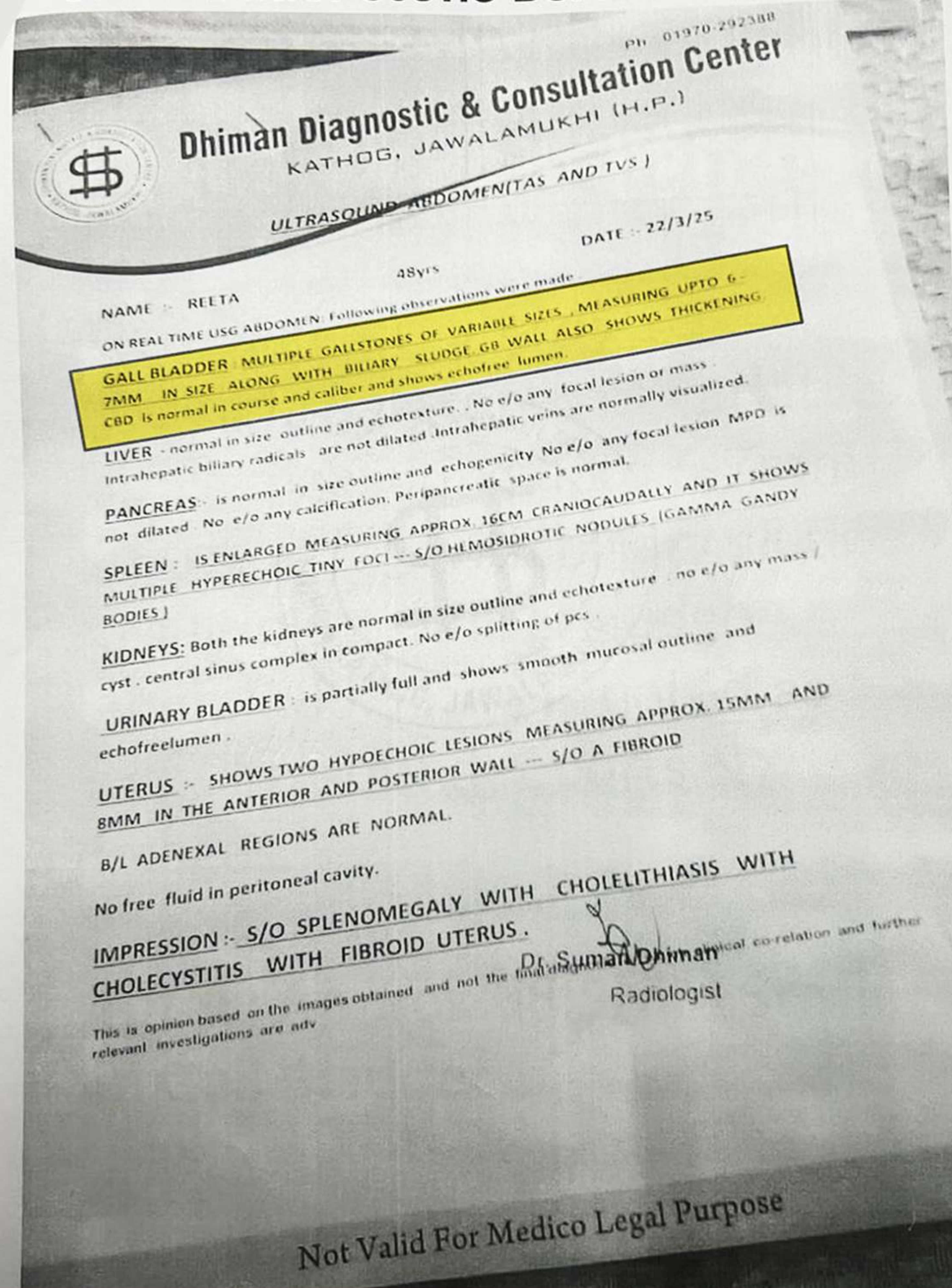

Before Medicine

Gall Bladder: Shows a Multiple gallstones of variable sizes, measuring upto 6-7mm in size along with biliary sludge (Multiple calculi & sludge approx.88.5mm) is noted as per ultrasound reports & images.

Total : Approx.88.5MM Stone in Gall Bladder.

After Medicine

100%
Removed

Total : No Stone Found.
100% stone removed from Gall Bladder after 120 Days of Course.

88.5mm Stone Removed from 1st Course

Gallbladder Stone After Medicine



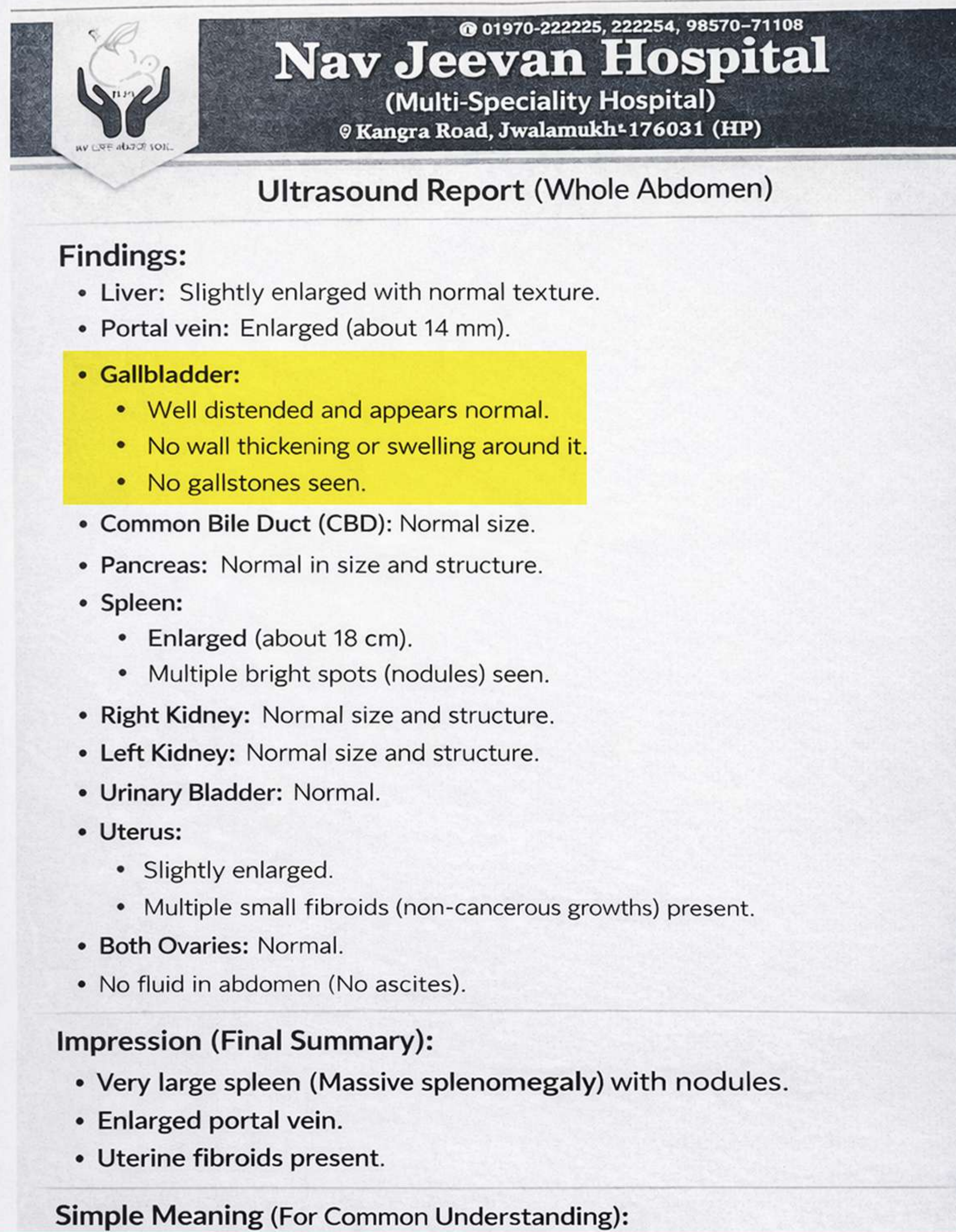

After Medicine

100%
Removed

Total : No Stone Found.
100% stone removed from Gall Bladder after 120 Days of Course.

88.5mm Stone Removed from 1st Course

2 लाख+लोग आजमा चुके हैं, आप भी आजमाएँ
हर प्रकार की पथरी से मुक्ति पायें।



करण सिंह वैद्य

आयुर्वेदिक विशेषज्ञ

BOOK YOUR
CONSULTATION82196-58454
88947-72187
80911-34027

करण सिंह वैद्य
आयुर्वेदिक क्लिनिक
आंजी, डाकघर - बरोग,
जिला- सोलन,
हिमाचल प्रदेश - 173211

Visit Us-

thekaransinghvaidh.com



KARAN SINGH VAIDH
Ancient Ayurvedas



गॉलब्लैडर स्टोन

PATIENT FEEDBACK

मेरा नाम **प्रेमलता** है। मैं प्रेमलता विला, रावली, पी.ओ. कोबाग, तहसील धर्मपुर, जिला शिमला, हिमाचल प्रदेश की निवासी हूँ। मुझे गॉल ब्लैडर में कई पथरी (स्टोन) की समस्या थी, जिनका आकार लगभग 12 मिमी तक था और कुल मिलाकर लगभग **190mm** स्टोन थे।

मैंने **करण सिंह वैद्य** जी का आयुर्वेदिक कोर्स किया। पहले कोर्स में ही लगभग **50% स्टोन निकल गए** और लगभग 80 दिनों के कोर्स के बाद मेरी सभी पथरी पूरी तरह से समाप्त हो गई। अब मेरी रिपोर्ट में कोई भी स्टोन नहीं पाया गया।

मैं आयुर्वेद और **करण सिंह वैद्य** जी की दिल से आभारी हूँ, जिन्होंने बिना ऑपरेशन के मेरी इतनी बड़ी समस्या का समाधान किया।



प्रेमलता

Age: 52

Diseases: Gallbladder Stone

Address: Rowdy, P.O. Kobag, Tehsil Dhami

District: Shimla, **State:** Himachal Pradesh

BEFORE / AFTER पूरी रिपोर्ट पढ़ें >>>



Gall Bladder Stone Before Medicine

Premlata

Age : 50 Years

Sex : Female

UHID : PID114



Ref. By : Dr. self

Registered : 11 Jun 2025 09:32 AM

Reported :

ULTRASOUND WHOLE ABDOMEN

Hepatobiliary system

- The liver normal in size, normal in shape, position and echotexture. No e/o any focal lesion seen.

Gall Bladder

- Gall bladder is filled with multiple calculi largest 2x1.96cm .GB wall is diffusely thickened upto 6.8mm.
- Common Bile Duct measure 6.3mm, prominent and shows few calculi in its mid part in lumen largest 7.3mm. Mild IHBR dilatation seen.
- Portal vein is normal in course, caliber and shows echofree lumen

Pancreas and Spleen

- Pancreas normal in size and morphology. No e/o any parenchymal calcification or mass lesion is seen. Main pancreatic duct is not dilated.
- Spleen normal in size and echotexture.

Kidneys

- Both the kidneys are visualized and normal in size, shape, position and echotexture. Cortico-medullary differentiation is well maintained.
- No e/o calculus, hydronephrosis in either kidney.

Urinary Bladder and Uterus

- Urinary Bladder is minimally distended, lumen echofree.
- Bilateral adnexa clear
- No e/o any obvious bowel wall thickness is seen.
- No ascites seen.

IMPRESSION:

1. Cholelithiasis with chronic cholecystitis with choledocholithiasis with mild IHBR dilatation centrally.

*****END OF REPORT*****

Before Medicine

Gall Bladder: is filled with Multiple calculi largest of size approx.20mm(Multiple calculi approx.160mm) is noted as per ultrasound reports & images.

C.B.D Comman Bile Duct: Measure 6.3mm,prominent and shows a few calculi in its mid part in lumen largest 7.3mm (Few calculi approx. 30mm) is noted as per ultrasound reports & images.

Total : Approx.190MM Stone in Gall Bladder.

Gall Bladder Stone After Medicine

PREMLATA

Age : 52 Years

Sex : Female



Ref. By : Dr. self

Registered : 12 Sep 2025 10:21 AM

Reported : 12 Sep 2025 11:05 AM



EMINENT
IMAGING AND DIAGNOSTIC CENTRE
Your Health Our Priority

अल्ट्रासाउंड सेंटर

DR. NAVEEN KUMAR KASHYAP
MBBS, MD RADIOLOGIST, IGMC, SHIMLA
EX-SENIOR RESIDENT, IGMC, SHIMLA
TIMINGS: 9:30 AM TO 5 PM
SUNDAY CLOSED

ULTRASOUND ABDOMEN

Hepatobiliary system

- The liver normal in size (12.2cm) normal in shape, position and echotexture. No e/o any focal lesion seen. No evidence of intrahepatic biliary radical dilatation seen
- Common Bile Duct is normal in course, caliber and shows echofree lumen
- Portal vein is normal in course, caliber and shows echofree lumen

Gall Bladder, Pancreas and Spleen

- Gall bladder is distended and filled with multiple calculi largest – 12mm. GB wall thickness – 6.3mm, diffusely thick. Inflammation seen the surrounding the GB. No pericholecystic fluid seen.
- Pancreas normal in size and morphology. No e/o any parenchymal calcification or mass lesion is seen. Main pancreatic duct is not dilated.
- Spleen normal in size and shows normal echotexture. Splenic vein not dilated.

Kidneys

- Both the kidneys are visualized and normal in size, shape, position and echotexture. Cortico-medullary differentiation is well maintained.
- Right kidney - No HDN seen. No calculus seen.
- Left kidney - No HDN seen. No calculus seen.
- No e/o focal lesion in either kidney.

Urinary Bladder and Adnexa

- Urinary Bladder is distended, normal, lumen echofree. UB wall thickness – 4.8mm, mildly thickened.
- Bilateral adnexa normal.
- No e/o any obvious bowel wall thickness is seen.
- No ascites seen.

IMPRESSION:

1. Cholelithiasis with acute cholecystitis.

2. Mild cystitis.

... END OF REPORT...

DR. NAVEEN KASHYAP, MBBS, MD RADIOLOGIST, EX-SENIOR RESIDENT, IGMC, SHIMLA, CONSULTANT RADIOLOGIST, REG.NO.2157 (HPMC)

(In Case of any discrepancy due to machine error or typing, please get it rectified immediately) Page

After Medicine

94MM

Removed

Total : GB is distended & filled with multiple stones largest of size 12mm and other few calculi in mid part of lumen are 100% removed from Gall Bladder after 80 Days of Course.

50% Stone Removed from 1st Course



KARAN SINGH VAIDH
Ancient Ayurvedas



2 लाख+लोग आजमा चुके हैं, आप भी आजमाएँ हर प्रकार की पथरी से मुक्ति पायें।

करण सिंह वैद्य

आयुर्वेदिक विशेषज्ञ

BOOK YOUR CONSULTATION

82196-58454
88947-72187
80911-34027

Karan Singh Vaidh
Ayurvedic Hospital,
Radhasoami Satsang Ghar
Road, Rebaun, Deoghat,
Anji, Solan,
Himachal Pradesh 1732111



Visit Us-

thekaransinghvaidh.com